STERLING HOSPITAL, BALFOUR
Ref. DR M S DR S U DR AT
A3108466
VC218 130900
HFD
Kam/REG

TRINITY CHD, MR SHALEEN S7YM H
12/20/40/100
108/188 W 57Y
STUDY 1
108/2018
1/20/20 1PM
10-2000

Ref. DR M S DR S U DR AT
A3108466
VC218 130900
HFD
Kam/REG



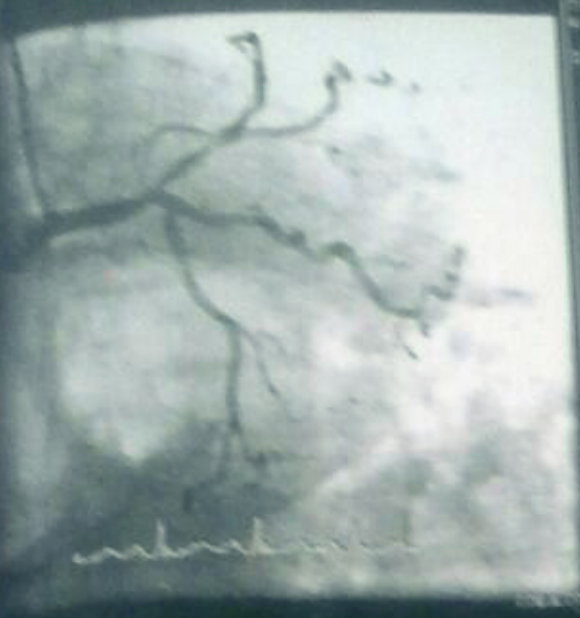

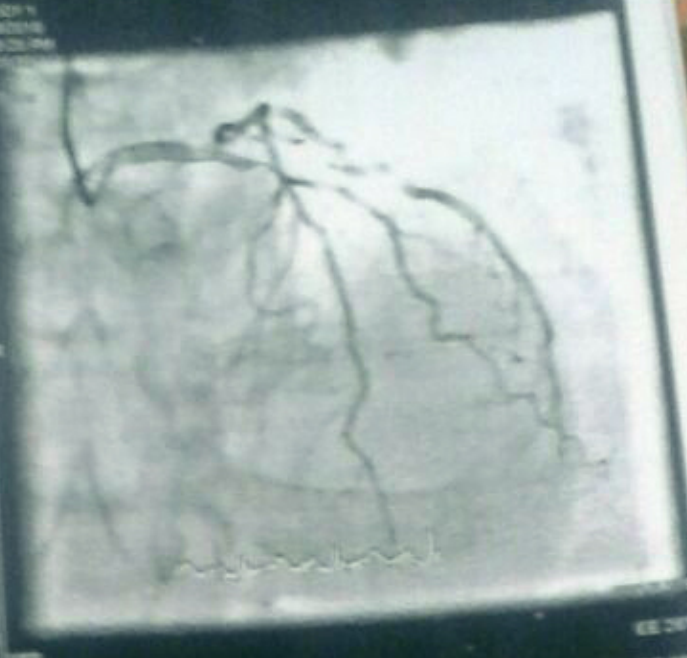

EE 27%
DDO 60%

EE 20%
DDO 60%

WWW 1850 DR 4085
WC 2100 JC 2047

WWW 1850 DR 4085
WC 1894 JC 2047

STERLING HOSPITAL, BALFOUR
Ref. DR M S DR S U DR AT
A3108466
VC218 130900
HFD
Kam/REG

STERLING HOSPITAL, BALFOUR
Ref. DR M S DR S U DR AT
A3108466
VC218 130900
HFD
Kam/REG

TRINITY CHD, MR SHALEEN S7YM H
12/20/40/100
108/188 W 57Y
STUDY 1
108/2018
1/20/20 1PM
10-2000

STERLING HOSPITAL, BALFOUR
Ref. DR M S DR S U DR AT
A3108466
VC218 130900
HFD
Kam/REG



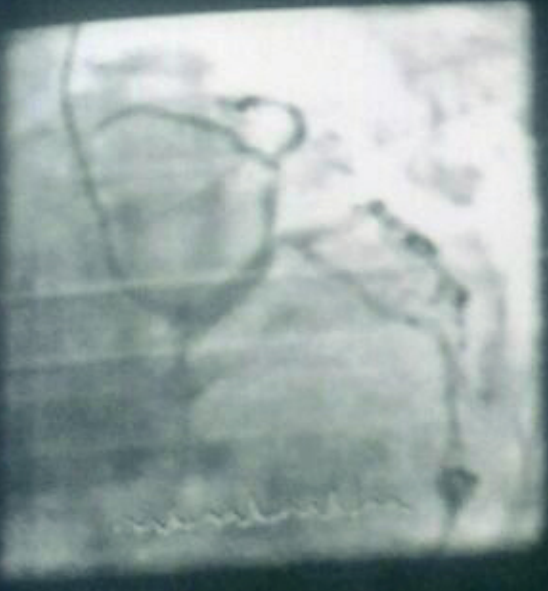

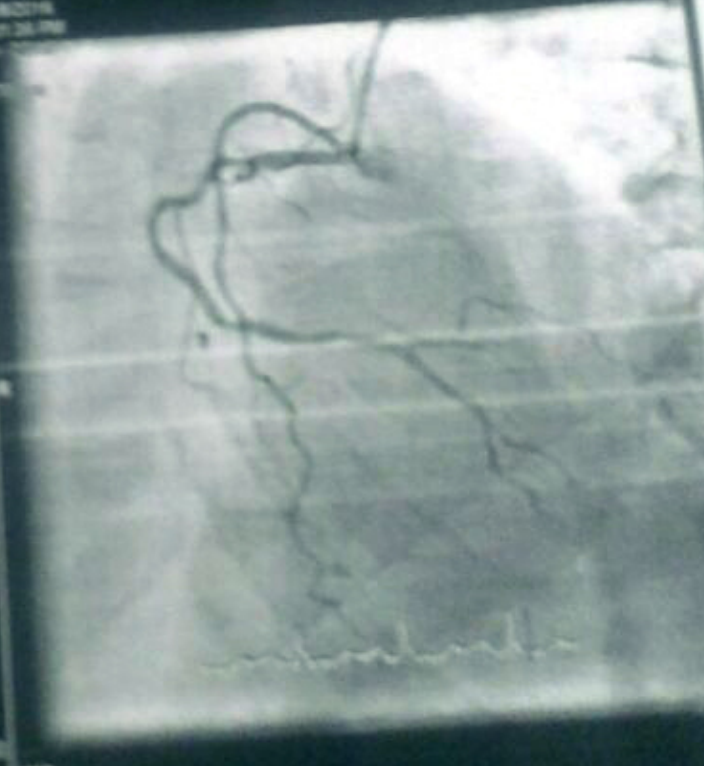

EE 12%
DDO 60%

WWW 1850 DR 4085
WC 2100 JC 2047

WWW 1850 DR 4085
WC 2100 JC 2047

WWW 1850 DR 4085
WC 1894 JC 2047

DEPARTMENT OF CARDIOLOGY

Reg. No. : 40753
Patient Name : Mr. Shaillesh Mansukhlal Trivedi
Procedure Date : 08/10/2016
Procedure : Coronary Angiography
Primary Cardiologist : Dr. Mridul Sharma/ Dr. Satyam Udhreja/Dr. Ankur Thummar

SH. No : 121329

Age/Sex : 57 Yrs/M

CORONARY ANGIOGRAPHY REPORT

Haemodynamic Status

Pressure : 120/70 mm of Hg HR : 70 bpm
Approach : Right Radial Approach

Left main coronary Artery : Distal segment shows 30% lesion.

Left anterior descending Artery : Large size type III vessel shows proximal 95% ulcerated lesion.

Left Circumflex Artery : Non dominant vessel shows plaquing in proximal part. Large size OM1 is normal.

Right coronary Artery : Dominant vessel. Diffuse segment shows 70-75% lesion mid part.

CONCLUSION

: DM type II
HTN
CAD - Recent Anterior Wall MI
Post MI Angina
Double Vessel Disease
Mild LV Dysfunction

ADVISE

: CABG / Multivessel PCI.



DR. MRIDUL SHARMA
MD, DM (Cardiology, AISM), FAPSC, FESC, FSCAI, FACC
Head-Dept. of Cardiology
DR. INTERVENTIONAL CARDIOLOGIST

Dr. SATYAM UDHREJA
MD, DM (Cardiology)
Consultant Cardiologist
INTERVENTIONAL CARDIOLOGIST

Dr. ANKUR THUMMAR
MD, DM Cardiology (Int
INTERVENTIONAL CARDIOLOGIST

STERLING HOSPITAL - a unit of "Sterling Adhile India Pvt. Ltd." | CIN # U85110GJ000001009121

Rajkot : - Plot No. 251, 150 ft. Ring Road, Nr. Rajya Circle, Rajkot - 360 002, Gujarat. Tel : 0283-294 411

Regd. Off. : - Sterling Hospital Road, Meinagar, Ahmedabad - 380 052, Gujarat. Tel : +91 79-4003 1111 Fax : +91

Presence of Ahmedabad, Vadodra, Rajkot & Gandhinagar

Info@sterlinghospitals.com | www.sterlinghospitals.com



Dr. Dharmesh Solanki
MD, DM, FRCR, FRCR, FRCR, FRCR, FRCR

Dr. Jaydeep Desai
MD, DM, FRCR, FRCR, FRCR

2.42.2016
10/10/16
Dr. Jaydeep Desai
Interventional Cardiologist
98772006186

Stent

10/10/16



2 Stents:



DEPARTMENT OF CARDIOLOGY
ECHOCARDIOGRAPHY & COLOR DOPPLER

Patient Name	: Shailesh Trivedi	Age	: 57yrs
OPD/IPD	: IPD	SR. No.	: 12132
Ref. By	: Dr. M.S/Dr. S.U/Dr. A.T	LP. No.	: 40753
Echo Done Date	: 08/10/16	Bed. No.	: 202.5
Report Date	: 08/10/16	Performed By	: Dr. Maulik

SUMMARY OF 2D ECHO

Mid & Apical IVS, LV Apex are hypokinetic.

Overall LVEF - 45%.

Mild Mitral Regurgitation.

Aortic Sclerosis.
No AS/AR.

Trivial Tricuspid Regurgitation.
Good RV systolic function.

IVS - Intact.

No clot/vegetation/Thrombus.

No Pericardial effusion.

FINAL IMPRESSION.

CAD - RWMA (As described in text).
Mild LV Systolic Dysfunction.
No PAH.
LV Diastolic Dysfunction. Grade - I.

DR. MRIDUL SHARMA
MD, DM (Cardiology, AIIMS), FAPSR, FSCAI, FACC
Head Dept. of Cardiology,
SIL INTERVENTIONAL CARDIOLOGIST

DR. NISHANT SIRODARIYA
MB, D. CARDIOLOGY,
Consultant Noninvasive Cardiologist

DR. SATYAM UDHREJA
MD, DM (Cardiology),
Consultant Interventional Cardiologist

DR. ANKUR TI
MD, DM (Cardiology)
Consultant Interv

Hansalia M. L.
DR. MAULIK HANSALIA
MB, D. CARDIOLOGY,
Consultant Noninvasive Cardiologist

STERLING HOSPITAL - a unit of "Sterling Addlife India Pvt. Ltd." | CIN # UBS1100G12000PTC00
Rajkot : - Plot No. 251, 150 ft. Ring Road, Nr. Rava Circle, Rajkot - 360 002, Gujarat. Tel : 0291-3

Regd. Off. : - Sterling Hospital Road, Maninagar, Ahmedabad - 380 052, Gujarat. Tel : +91 79-4001 1111 Fax
Presently at Ahmedabad, Vadodra, Rajkot & Gandhinagar